



CASE REPORT

Complete Heart Block in a Patient with COVID-19

Ricardo J Villasmil, MD^{1*}, Christian J Lorenzo, MD¹, Qassem K Abdelal, MD¹, Jorge I Conte, MD¹, Natalia Lattanzio, MD¹, Wilhelmine Wiese-Rometsch, MD¹ and Henry G Cheng, MD²

¹Department of Medicine, Sarasota Memorial Hospital, Florida State University College of Medicine, Sarasota, Florida, USA

²Heart Specialist of Sarasota, Sarasota Memorial Hospital, Sarasota, Florida, USA



***Corresponding author:** Ricardo Villasmil, MD, Department of Internal Medicine, Sarasota Memorial Hospital, Florida State University College of Medicine, 1700 S Tamiami Trail Sarasota, FL 34239, USA, Tel: (786)365-3239

Abstract

The severe acute respiratory syndrome coronavirus 2 (SARS-CoV-2) pandemic has been reported to cause cardiac complications including myocarditis, acute myocardial infarction (AMI) and various tachyarrhythmias. We present a 63-year-old male who developed nonreversible symptomatic bradycardia due to advanced atrioventricular block (AV) requiring pacemaker placement in the setting of severe SARS-CoV-2 pneumonia.

Abbreviations

COVID-19: Coronavirus disease-2019; SARS-CoV-2: Severe acute respiratory syndrome coronavirus; IV: Intravenous; AMI: Acute myocardial infarction; ARDS: Acute respiratory distress syndrome; ACE2: Angiotensin converting enzyme 2; AV: Atrioventricular; AF: Atrial fibrillation; PCR: Polymerase chain reaction; ICU: Intensive care unit

Introduction

SARS-CoV-2 is a novel coronavirus identified as the pathogen responsible for causing the coronavirus disease 2019 (COVID-19) global pandemic; with number of cases rising and in the absence of an effective treatment, it remains a major health care concern. The clinical course of SARS-CoV-2 infection has been heavily characterized by lower respiratory-like symptoms which include fever, cough and dyspnea as a result of pneumonia or the feared complication of acute respiratory distress syndrome (ARDS) [1]. As the disease continues to spread worldwide, there has been evidence of extrapulmonary manifestations of COVID-19. The cardiovascular system can also be targeted with complications including myocardial injury, myocarditis, arrhythmias, heart

failure and acute myocardial infarction [2]. Data from the Wuhan, China cohort demonstrate that myocardial injury is common finding that presents in 19.7% of patients and it is associated with more complications and higher mortality rates [3]. The effect on the conduction system resulting in bradyarrhythmias and atrioventricular blocks remains poorly understood. We describe a case of nonreversible bradycardia resulting from high grade atrioventricular block in patient with COVID-19 infection requiring pacemaker implantation.

Case Report

A 63-year-old male presented to the emergency department with worsening dyspnea, fevers and cough for 1 week after traveling from New York. His past medical history was significant for hypertension and paroxysmal atrial fibrillation (AF) not on anticoagulation. His home medications include amlodipine 5 mg daily and metoprolol succinate 100 mg once daily. Upon presentation, vital signs were notable for fever of 100.5 °F, elevated blood pressure of 172/84 mmHg, heart rate of 101 beats/min, respiratory rate of 35 and oxygen saturation of 75% breathing ambient air. Physical examination is significant for a well-developed man in severe respiratory distress, normal S1/S2; tachycardia; regular rhythm without murmurs, rubs, gallops, jugular venous distention or peripheral edema. Pulmonary auscultation revealed rales bilaterally.

Laboratory testing revealed leukocytosis of 17.2 K/ μ l, elevated lactate dehydrogenase of 812 U/L, elevated C-reactive protein of 26.8 mg/dL, and an elevated



Citation: Villasmil RJ, Lorenzo CJ, Abdelal QK, Conte JI, Lattanzio N, et al. (2021) Complete Heart Block in a Patient with COVID-19. Int Arch Cardiovasc Dis 5:039. doi.org/10.23937/2643-3966/1710039

Accepted: March 29, 2021; **Published:** March 31, 2021

Copyright: © 2021 Villasmil RJ, et al. This is an open-access article distributed under the terms of the Creative Commons Attribution License, which permits unrestricted use, distribution, and reproduction in any medium, provided the original author and source are credited.

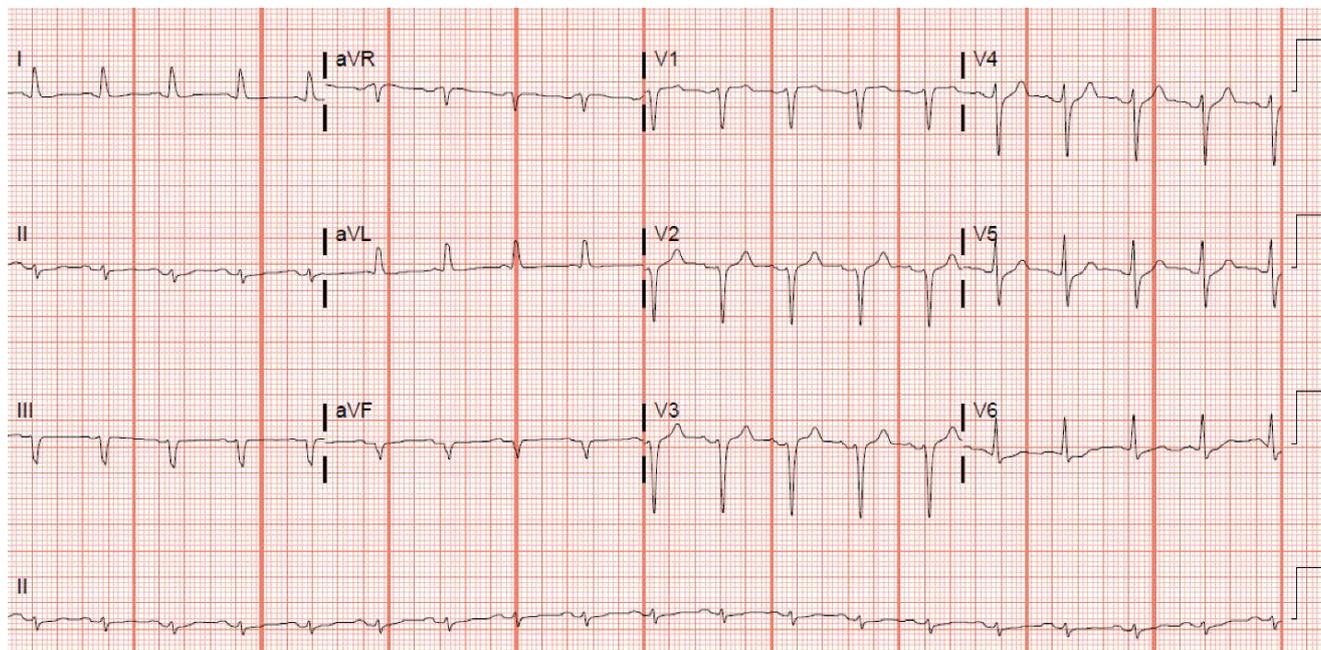

Figure 1: Electrocardiogram: Electrocardiogram showing sinus tachycardia.

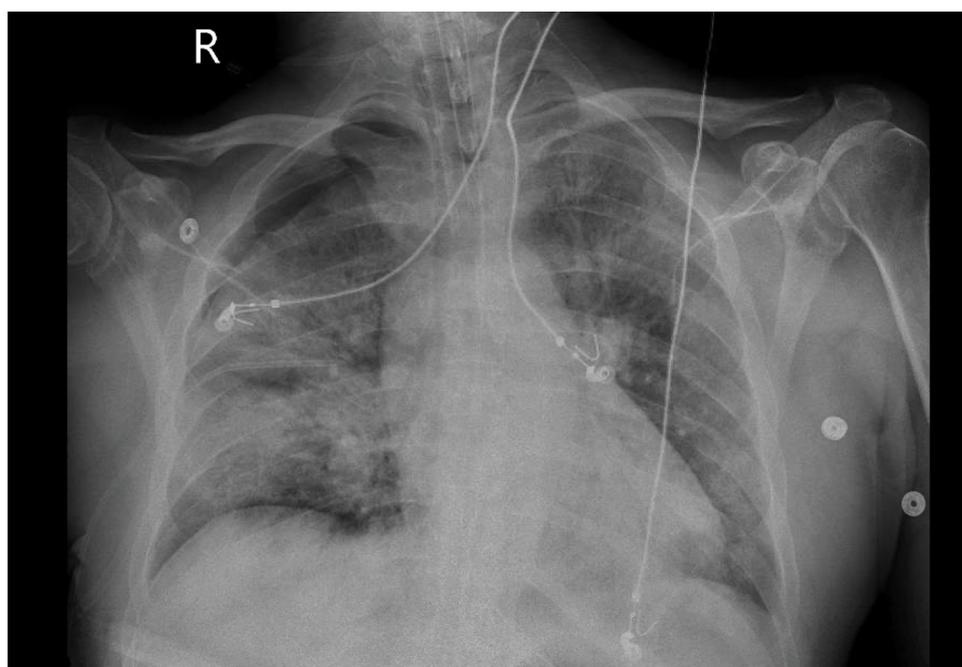

Figure 2: Chest X-Ray: Chest radiograph demonstrating diffuse lung disease, moderate right-sided pneumothorax and well positioned endotracheal tube.

D-dimer level of 19.56 mg/L. Serum chemistry revealed a potassium of 5.1 mmol/L, magnesium of 2.6 mg/dL, calcium of 8.3 mg/dL and an elevated creatinine of 2.62 mg/dL without an available baseline with a GFR of 25 mL/min. Influenza A/B polymerase chain reaction (PCR) and viral respiratory panel were negative. PCR testing for SARS-CoV-2 returned positive. Electrocardiogram revealed sinus tachycardia with a heart rate of 111 beats/min and no evidence of atrioventricular block (Figure 1). Initial troponin was negative at 0.02 ng/mL. Chest X-ray post-intubation demonstrated a small right apical pneumothorax with bilateral diffuse ground-glass infiltrates

(Figure 2). N-terminal-pro-B-type natriuretic peptide elevated at 8860. Echocardiogram revealed mild concentric left ventricular hypertrophy with left ventricular ejection fraction of 60-65%, normal left atrium size, normal right ventricle size and function, trivial pericardial effusion and moderately elevated pulmonary artery systolic pressure. He was noted to have grade I diastolic dysfunction with diastolic parameters of E/e' of 9.14 cm/s, TR velocity of 3.3 m/s, E/A of 0.7 and left atrial volume index of 24.7 ml/m².

The patient was admitted to the intensive care unit (ICU). Initial management included intravenous fluid,



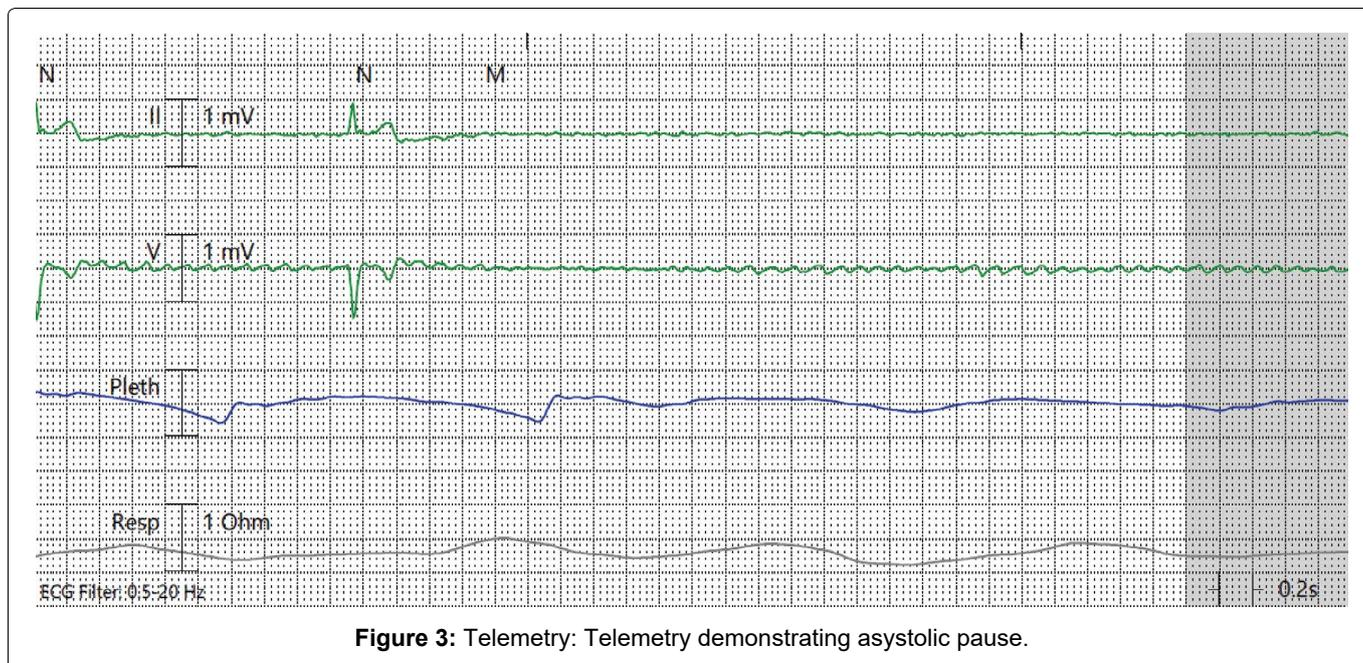

and hydroxychloroquine 400 mg once daily. Empiric ceftriaxone 2 gm once daily and doxycycline 100 mg twice daily were used for possible superimposed bacterial pneumonia in the setting of SARS-CoV-2 infection for a total of 7 days. He received one dose of vancomycin 2000 mg which was discontinued following negative methicillin-resistant *Staphylococcus aureus* screen. Although initially hypertensive, he became hypotensive causing hemodynamic compromise despite IV fluid administration requiring inotropic support. Inotropic support was provided with norepinephrine. He required continuous renal replacement therapy due to acute kidney injury and close hemodynamic monitoring. Hydroxychloroquine was discontinued after 5 days as a result of QTc prolongation. Additionally, a single dose of IL-6 inhibitor tocilizumab was administered. Blood, urine and sputum cultures resulted negative. Two days later, he was noted to have AF with rapid ventricular response with a heart rate of 116 beats/min with conversion pauses up to 5 seconds while on IV diltiazem drip. He was anticoagulated with heparin due to a CHADSVASc of 1. Esmolol drip was transiently started but discontinued due to hypotension. The patient's course was remarkable for tenuous hemodynamics with labile tachy-bradycardia syndrome despite gradual uptitration of metoprolol tartrate to 50 mg twice daily and low dose digoxin ζ IV daily in the setting of recovered renal function. He developed a 23 second complete AV block that resulted in hemodynamic instability requiring brief advanced cardiac life support protocols (Figure 3). Initially, this was thought to be secondary to a mucous plug triggering a Bezhold-Jarisch reflex while on both digoxin 0.25 once daily and metoprolol 50 mg twice daily, which were discontinued, and he underwent bronchoscopy with removal of moderate thick secretions from central airways. Despite discontinuing rate-controlling agents, 10 days later, he experienced several additional episodes of complete AV block lasting up to 15 seconds. Elec-

trocardiogram obtained after both pauses revealed AF with normal QTc. His overall clinical course had markedly improved, yet he continued to have significant tachy-bradycardia episodes. In the absence of underlying reversible etiology, a dual lead permanent pacemaker was placed. Following pacemaker placement his clinical condition improved and he was discharged to an acute rehabilitation facility.

Discussion

Although individuals with preexisting cardiovascular disease and COVID-19 have increased risk of mortality, the exact pathogenesis of cardiac involvement is poorly understood [4]. One ongoing theory involves viral port of entry. The virus invades host cells by binding Angiotensin-converting enzyme 2 (ACE2), a protein found in high concentration in pneumocytes and cardiac myocytes involved in breaking down a proinflammatory molecule called angiotensin II [5]. Once the virus binds ACE2, it dysregulates this protective mechanism leading to pneumocyte and myocyte injury. As the virus continues to replicate, a state of systemic inflammation with massive cytokine release ensues, leading to myocardial injury, ARDS and multiorgan dysfunction. Reports regarding acute cardiac injury have shown that cardiac troponin I levels were significantly higher with associated EKG abnormalities in those with severe COVID-19 [6].

Dysrhythmias, and other cardiovascular manifestations seen as a consequence of SARS-CoV-2 infections, are present in 17% of hospitalized and 44% of ICU patients infected with COVID-19 [7]. The exact mechanism is poorly understood but severe hypoxia, electrolyte derangements and cytokine surge are viewed as possible contributors. Additionally, it remains unclear what medications are beneficial for patients, as many of the treatment regimens currently being trialed can potentiate arrhythmias via QTc prolongation. Our patient developed

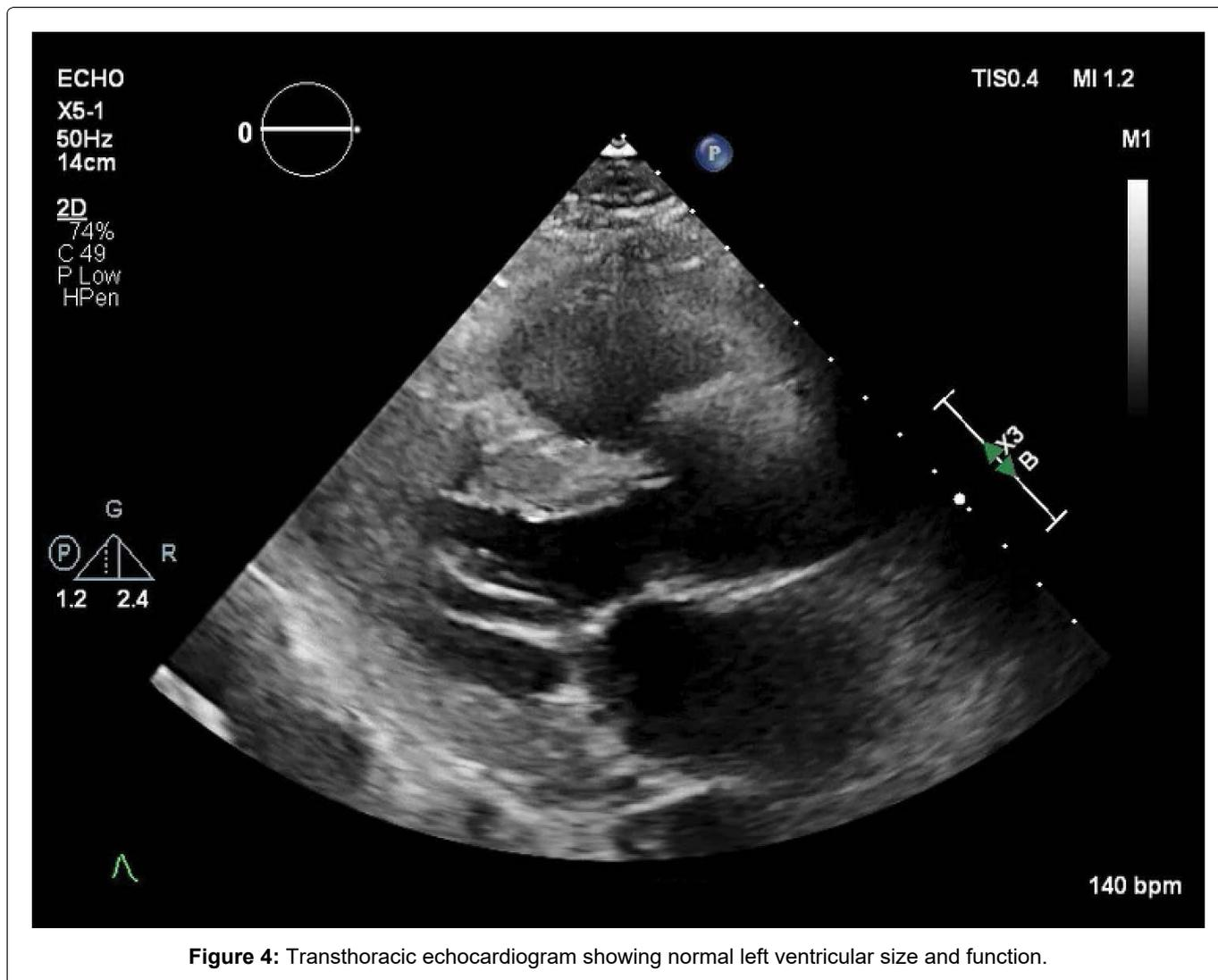

Figure 4: Transthoracic echocardiogram showing normal left ventricular size and function.

episodes of profound symptomatic bradycardia with evidence of AV block. Reversible causes such as electrolyte imbalances, medication side effects and physiological causes were initially addressed, and he continued to have these episodes despite clinical improvement from SARS-CoV-2 infection.

The proposed mechanism for COVID-19-induced high degree AV block is not well understood. An important aspect to consider is the impact of the “cytokine storm” that is produced in response to the virus which results in elevated levels of proinflammatory molecules like TNF- α , IL-1 and IL-6. Literature suggests inflammatory cytokines can modulate expression and function of ion channels by acting directly on cardiac myocytes and indirectly through systemic effects perhaps leading to conduction disturbances [8]. Another plausible explanation is direct involvement of the AV node by SARS-CoV-2 as studies in animal models have shown to the presence of ACE2 receptors throughout the conduction system [3,9-11]. New onset AV nodal disease can occur in critically ill patients, myocarditis and ischemic heart disease. Our patient had normal cardiac biomarkers except for elevated pro-BNP levels and normal left ventricular function which suggest against overt myocardial involvement. The elevated pro-BNP

level is likely secondary to diastolic heart failure in the setting of hypertensive heart disease as evident by ventricular hypertrophy and diastolic dysfunction seen on echocardiogram (Figure 4). It is possible that COVID-19 infection may be a precipitating factor to progression and unmask individuals with asymptomatic heart failure with preserved ejection fraction.

This case highlights the importance of monitoring for extrapulmonary manifestations in patients with COVID-19 infection, particularly unusual cardiovascular complications. We hypothesize subclinical myocarditis caused by COVID-19 resulted in AV nodal dysfunction leading to heart block. Whether the AV nodal dysfunction is due to direct viral involvement or the severe inflammatory response is yet to be determined. However, clinicians must consider a multidisciplinary approach to diagnose and monitor for myocardial injury, tachyarrhythmia and atrioventricular blocks in patients being treated for COVID-19. Further research is needed to characterize mechanism of injury and arrhythmia burden to better guide developing therapies.

References

1. Chen N, Zhou M, Dong X, Qu J, Gong F, et al. (2020) Epidemiological and clinical characteristics of 99 cases of

- 2019 novel coronavirus pneumonia in Wuhan, China: A descriptive study. *Lancet* 395: 507-513.
2. Long B, Brady WJ, Koyfman A, Gottlieb M (2020) Cardiovascular complications in COVID-19. *Am J Emerg Med* 38: 1504-1507.
 3. Shi S, Qin M, Shen B, Cai Y, Liu T, et al. (2020) Association of cardiac Injury with mortality in hospitalized patients with COVID-19 in Wuhan, China. *JAMA Cardiol* 5: 802-810.
 4. Li B, Yang J, Zhao F, Zhi L, Wang X, et al. (2020) Prevalence and impact of cardiovascular metabolic diseases on COVID-19 in China. *Clin Res Cardiol* 109: 531-538.
 5. Driggin E, Madhavan MV, Bikdeli B, Chuich T, Laracy J, et al. (2020) Cardiovascular considerations for patients, health care workers, and health systems during the COVID-19 pandemic. *J Am Coll Cardiol* 75: 2352-2371.
 6. Yu CM, Wong RSM, Wu EB, Kong SL, Wong J, et al. (2006) Cardiovascular complications of severe acute respiratory syndrome. *Postgrad Med J* 82: 140-144.
 7. Wang D, Hu B, Hu C, Zhu F, Liu X, et al. (2020) Clinical characteristics of 138 hospitalized patients with 2019 novel coronavirus-infected pneumonia in Wuhan, China. *JAMA* 323: 1061-1069.
 8. Lazzerini PE, Capecchi PL, El-Sherif N, Laghi-Pasini F, Boutjdir M (2018) Emerging arrhythmic risk of autoimmune and inflammatory cardiac channelopathies. *J Am Heart Assoc* 7: e010595.
 9. Inciardi RM, Lupi L, Zaccone G, Italia L, Raffo M, et al. (2020) Cardiac Involvement in a patient with coronavirus disease 2019 (COVID-19). *JAMA Cardiol* 5: 819-824.
 10. Huang C, Wang Y, Li X, Ren L, Zhao J, et al. (2020) Clinical features of patients infected with 2019 novel coronavirus in Wuhan, China. *Lancet* 395: 497-506.
 11. Saito K, JS Gutkind, JM Saavedra (1987) Angiotensin II binding sites in the conduction system of rat hearts. *American Journal of Physiology-Heart and Circulatory Physiology* 253: H1618-H1622.